Intestinal and Multivisceral Transplantation



Rakesh Sindhi, MD. Professor of Surgery University of Pittsburgh, Pittsburgh, PA.

Summary

- History and its lessons
- Intestine transplantation at Pittsburgh
- Intestine transplantation worldwide
- What is new

T.E. Starzl, H.A. Kaupp Jr **1960: Mass homotransplantation of abdominal organs in dogs** Surg Forum, 11 **(1960),** pp. 28–30



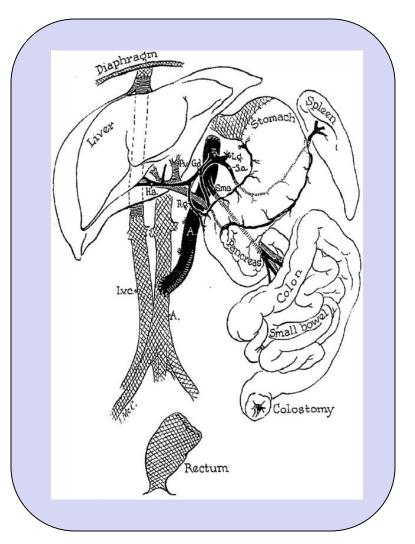

R.C. Lillehei, B. Goott, F.A. Miller: Homografts of the small bowel Surg Forum, 10 (1960), pp. 197–201

Transplantation of Multiple Abdominal Viscera

1989

Thomas E. Starzl, MD, PhD; Marc I. Rowe, MD; Satoru Todo, MD; Ronald Jaffe, MB, BCh; Andreas Tzakis, MD; Allen L. Hoffman, MD; Carlos Esquivel, MD, PhD; Kendrick A. Porter, MD, DSc; Raman Venkataramanan, PhD; Leonard Makowka, MD, PhD; Rene Duquesnoy, PhD

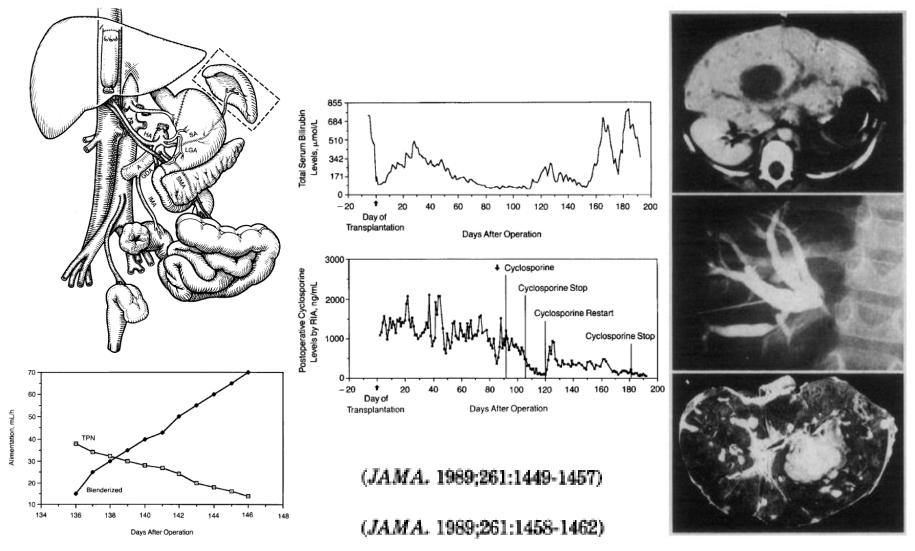

Small Bowel and Liver/Small Bowel Transplantation in Children

1993

Jorge Reyes, Andreas G. Tzakis, Satoru Todo, Bakr Nour, and Thomas E. Starzl Department of Surgery, University Health Center of Pittsburgh, University of Pittsburgh; and the Veterans Administration Medical Center, Pittsburgh, PA

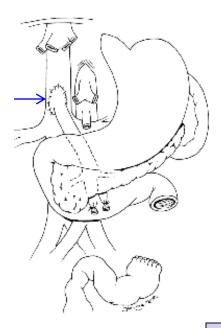

N=11 M:F 4:7 0.5-10.2 years L-ITx: ITx 8:3 **Alive 8, off TPN** Dead: 3, GVHD, PTLD, Bile leak

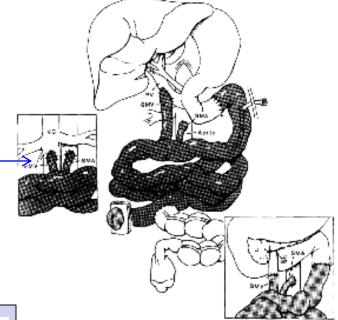

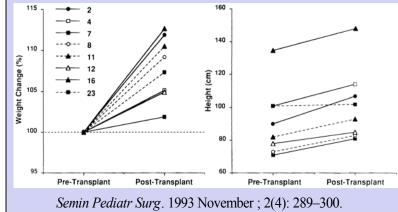

1990-1995

patients using tacrolimus and low-dose steroids. The first 63 patients, all but one treated 1 to 5 years ago, received either isolated grafts (n = 22), liver and intestinal grafts (n = 30), or multivisceral grafts (n = 11). Three more recipients of allografts who recently underwent surgery and one undergoing retransplantation were given unaltered donor bone marrow cells perioperatively as a biologic adjuvant.

Results

Of the first 63 recipients, 32 are alive: 28 have functioning primary grafts and 4 have resumed total parenteral nutrition after graft enterectomy. Thirty-five primary grafts were lost to technical and

- N=71 grafts in 67 recipients, 63 with one year follow-up
- 28 fuctioning grafts, 4 on TPN after enterectomy
- 35 graft losses-technical 10, rejection-6, infection-19
- Infection: Lymphoma-8, CMV-5, bacterial-6
- Contributors to graft loss: rejection, OKT3, steroid use, high FK levels, graft colon, CMV+ donor

difficult to pinpoint because of multiple interlocking factors (Fig. 6). The principal diagnosis was rejection in only 6 cases, whereas an infectious complication attributable to antirejection therapy was the major diagnosis in 19. The responsible microorganisms included bacteria and fungi (n = 6), but among the viruses, cytomegalovirus (CMV) alone accounted for nearly as many losses (n = 5). Moreover, Epstein–Barr virus (EBV) associated Bcell lymphomas occurred in 12 (19%) of the 63 patients, of whom 8 lost their grafts and died of this complication. Eleven of the 12 patients who developed the lymphomas had been treated with OKT3.

Retransplantation

Four patients underwent retransplantation on the same day as primary graft removal (two liver-intestine) or 1 to 2 months later (two intestine only). They died 47

Outcome Analysis of 71 Clinical Intestinal Transplantations 275

ative donor was used, but only 14% with a CMV-positive donor (Fig. 7). As recently reported in detail,³⁸ therapy that can regularly control this infection in other kinds of allograft recipients was only marginally effective in the intestinal recipient. Once the clinical diagnosis of CMV was made, the predominant target in essentially all cases was the intestinal allograft itself. The resulting ulcerations were associated with bacterial translocation.

Inclusion of a colonic segment in 29 patients was a significant risk factor. Significantly better graft survival was observed in 34 patients without the colon than with it (Fig. 8). Although the negative colon influence was more pronounced in adults it also was identified in the

History

- 1989: First successful isolated intestine transplant: Deltz, 1989; Goulet, 1990; Starzl, 1991.
- 1990: First successful liver-small bowel Tx, Grant et al
- **1995:** 71 consecutive intestine transplant procedures, 32 survivors, 28 off TPN, Todo and Starzl et al
- **2001:** <u>Medicare coverage</u> for intestine Tx in the U.S.
- 2015: 500 consecutive intestine transplants at Pittsburgh, Abu-Elmagd et al.
- 2016: Intestine transplant registry reports <u>3174 transplants</u> from <u>29 centers</u> representing <u>90%</u> of international activity



- Technically feasible: limit anastomotic leaks with duodenalsparing liver-small bowel composite graft
- Rejection, infection, lymphoma and GVHD common occurrences: avoid colon, avoid CMV+donors
- One-year survival roughly 50%
- Need for more effective less toxic immunosuppression

Intestine Transplantation today

- Multidisciplinary evaluation
- The procedure
- Expected challenges and adverse events
- Survival outcomes
- Growth

MULTIDISCIPLINARY Intestine transplant evaluation

Does clinical need exist, If so, which operation

- Short gut (TPN >50% calories) with complications: growth failure, liver failure, access failure
- Liver involved: biopsy, TPN cholestasis vs cirrhosis
- GI contrast studies: ? residual bowel, gut rehab procedures
- Motility studies: connect vs end-ileostomy, include stomach

Can the recipient undergo ITx safely, and make good use of organ

• Comorbidities: prematurity sequelae-bronchopulmonary dysplasia, irreversible CNS damage, mitochondrial disease

Is Psychosocial support adequate to handle

• Meds, compliance, surveillance requirements

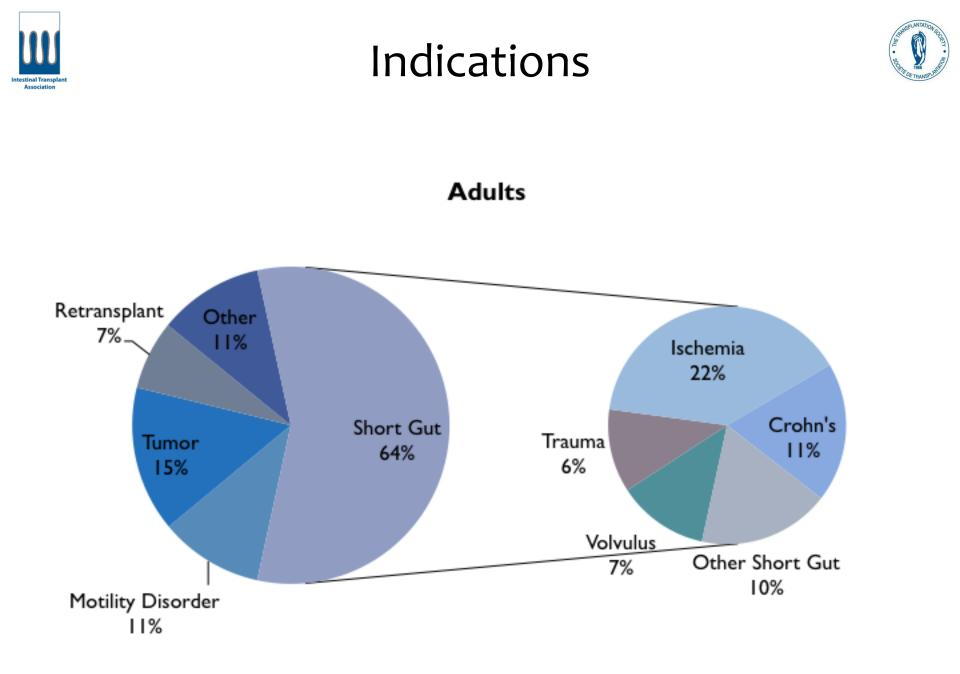

Intestinal Transplant Registry Report © 2016







Pediatric

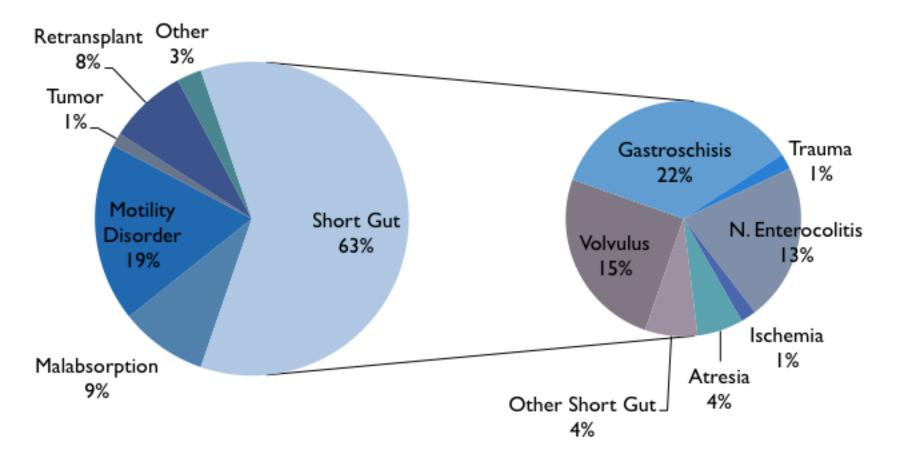

Intestinal Transplant Registry Report © 2016

The multivisceral donor and Intestine grafts

Sindhi, Transplantation, 1995

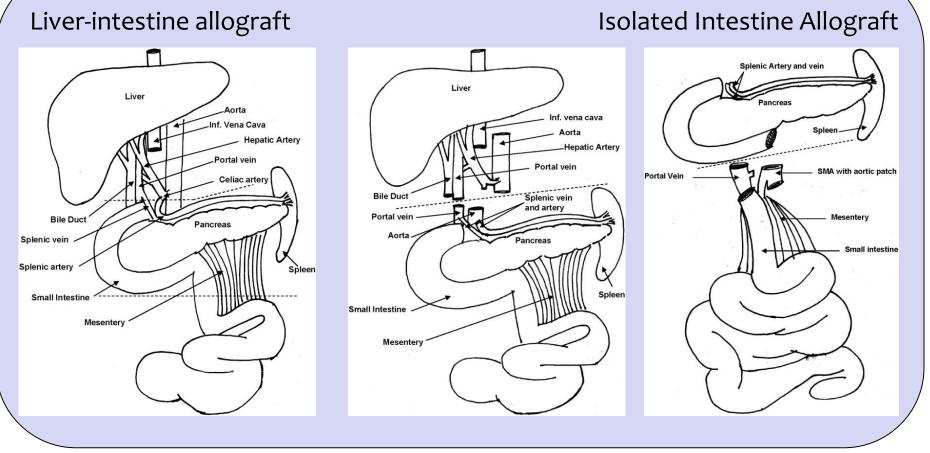

+ stomach = multivisceral

+ stomach = modified multivisceral

Intestine transplantation: procedure

Mazariegos, Celik et al 2016

Arterial conduit on Infrarenal aorta

SMV extension graft on infrarenal cava for Isolated intestine Tx Loop ileostomy, end colostomy, G-tube, J tube

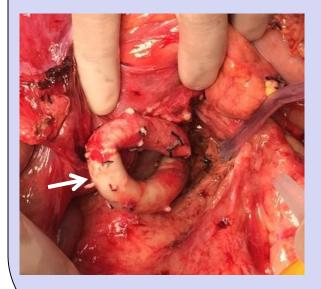

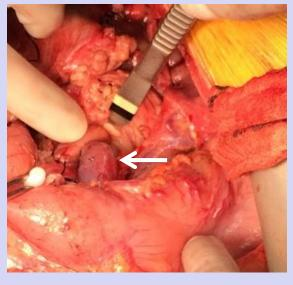

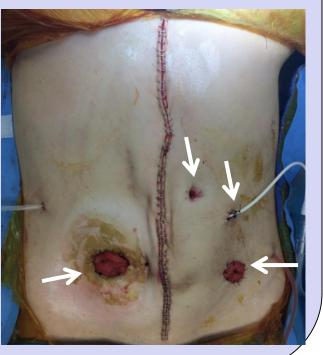

Same for isolated and Liver-intestine Tx

Upper caval venous outflow for Liver-intestine Avoid J-tube if bowel caliber is small

Abdominal domain and Wound management

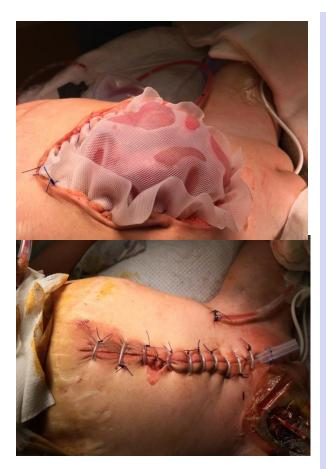

- Prevent abdominal compartment syndrome, silastic mesh
- Delayed closure: skin or biologic
- Avoid tension and excessive debridement
- NUTRITION

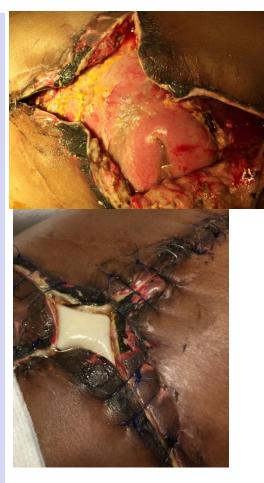

Skin + biologic

Skin closure

Challenge: Stomas

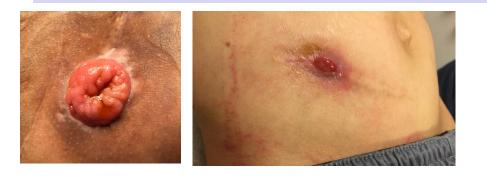

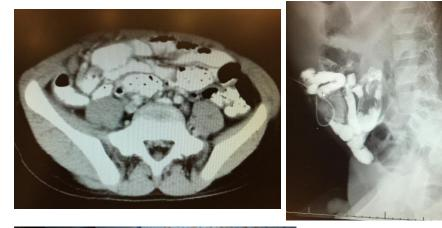

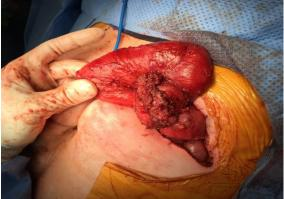

Early

- Avulsion: Vac dressing
- Prolapse: prevention fix mesentry, fix to peritoneal surface

Post-closure

- obstruction, recheck distal motility, reverse if needed
- Enterocutaneous fistula after closure
- **NUTRITION**

Challenge: Vessels

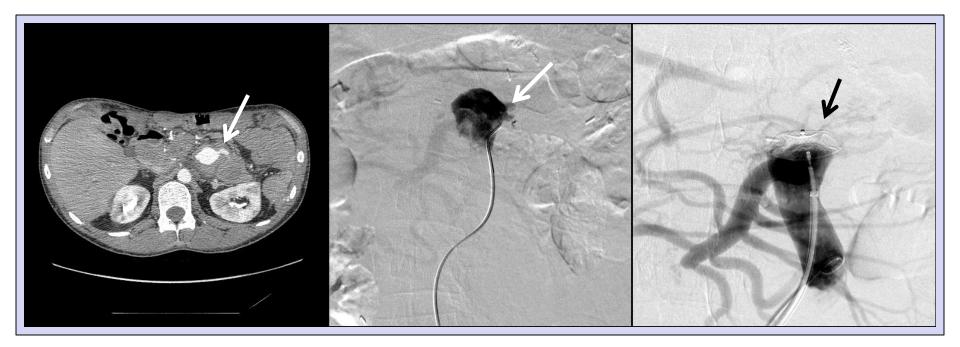

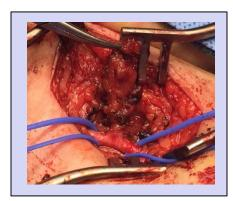

Pseudoaneurysm

- Prevention: generous bites during anastomosis, meticulous hemostasis of suture line
- Treatment: surgical if accessible, interventional radiology if intra-abdominal

Technical challenges and complications

- Abdominal compartment syndrome: delayed closure
- Bleeding
- **Volvulus:** isolated ITx, long vascular conduits to aorta and IVC, failure to fix mesentry
- **Paraplegia** (suprarenal conduit grafts)
- Pseudoaneurysm: aorto-aortic, tip of aortic conduit
- **Ureteric injury** in reTx or enterectomy or prior extensive surgery-stents
- Venous outflow stenosis-growth factor
- Stomal prolapse-fix mesentry, fix to peritoneal surface
- Enterocutaneous fistula

OVERALL PATIENT AND PRIMARY GRAFT SURVIVAL (n=244, 2016, Soltys, Celik, Mazariegos et al, 2016)

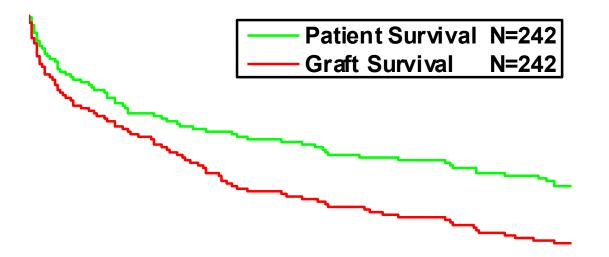

Survival: Induction vs no induction

Seminars in Pediatric Surgery, Volume 19, Issue 1, 2010, 68–77

Combined Liver-intestine

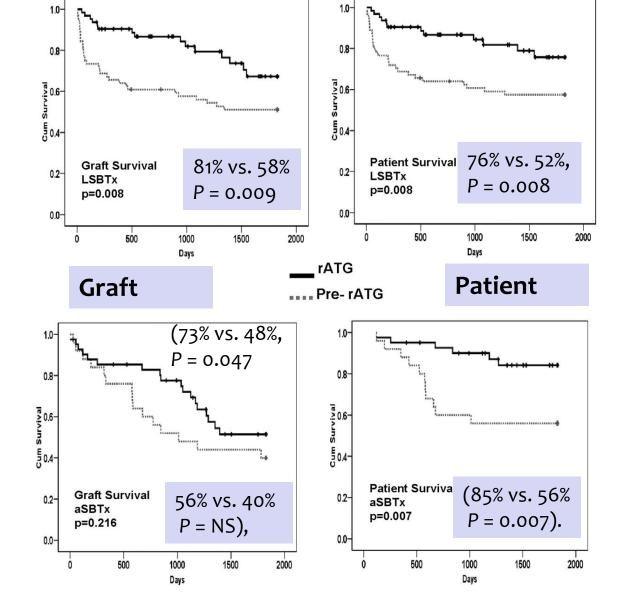

Intestine

Survival: Liver-containing allografts do better

Soltys, Celik, Mazariegos et al, 2016

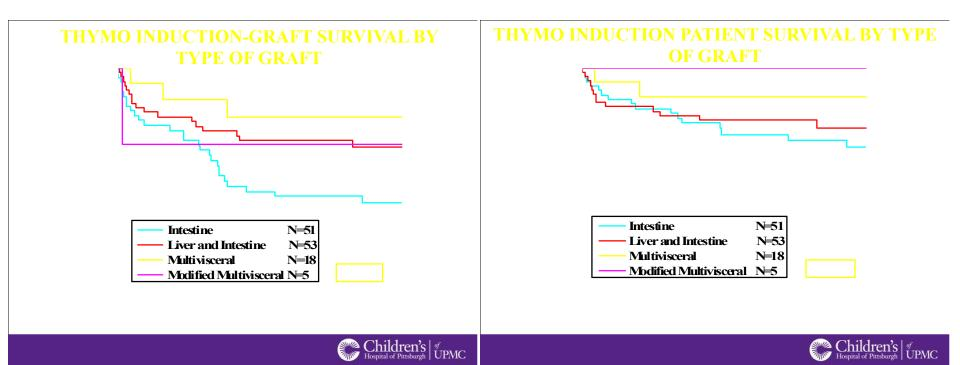

Problem:

Failure

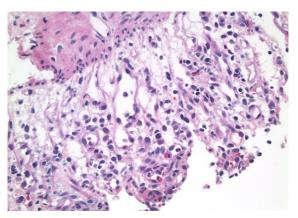

Acute cellular Rejection (30-60%)

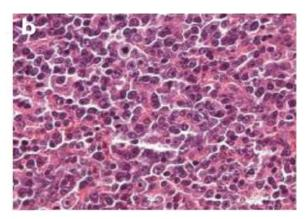

PTLD (10-12%)

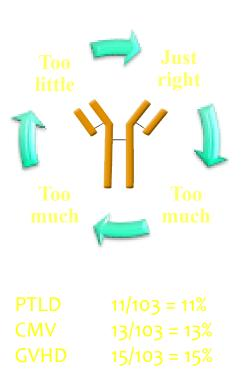

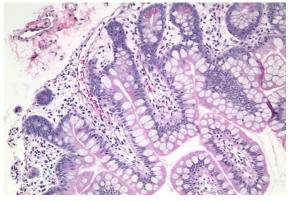

Normal (Rejection-free)

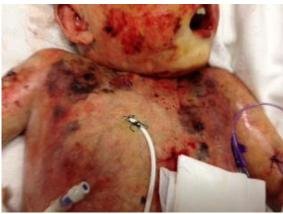

GVHD (10-12%)

Rejection

Cellular

30-60% 50% resistant Rejection-free 12-24% at 2 to 5y

Antibodymediated 10%

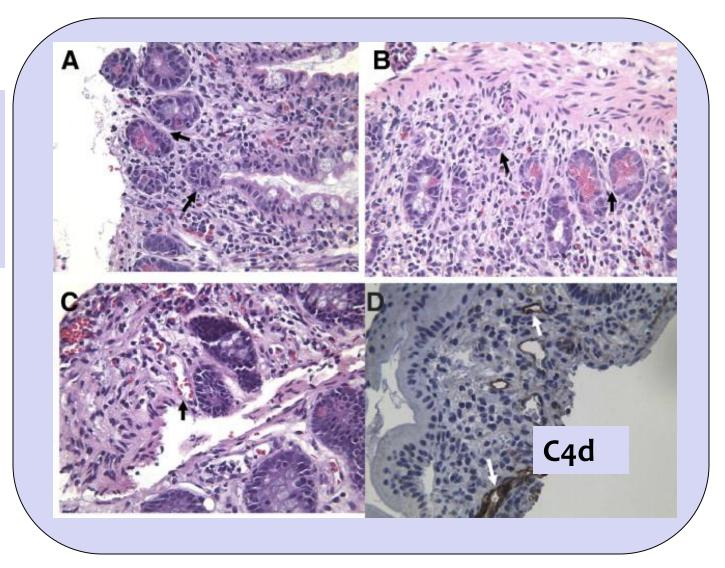

Late sequelae

Chronic rejection

Median time

39 months (22-67)

• ITx : Liver-intestine Tx 8/38, 21.05% vs. 2/65, 4.6%, p=0.017

Renal Failure

- Incidence 5/103, 4.6%
- Prior renal insufficiency 3/5, 60%

Steroid avoidance favors growth

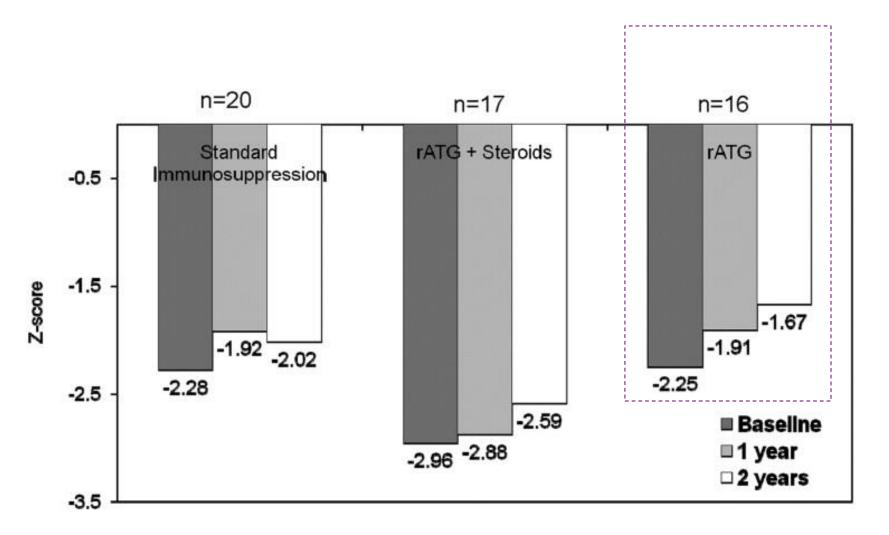

Seminars in Pediatric Surgery, Volume 19, Issue 1, 2010, 68-77

The state of Intestine Transplantation Internationally

- International Transplant Registry
- 90% of active centers report to the Registry
- Survival trends are improving
- Colon increasingly included in the allograft

Active Centres

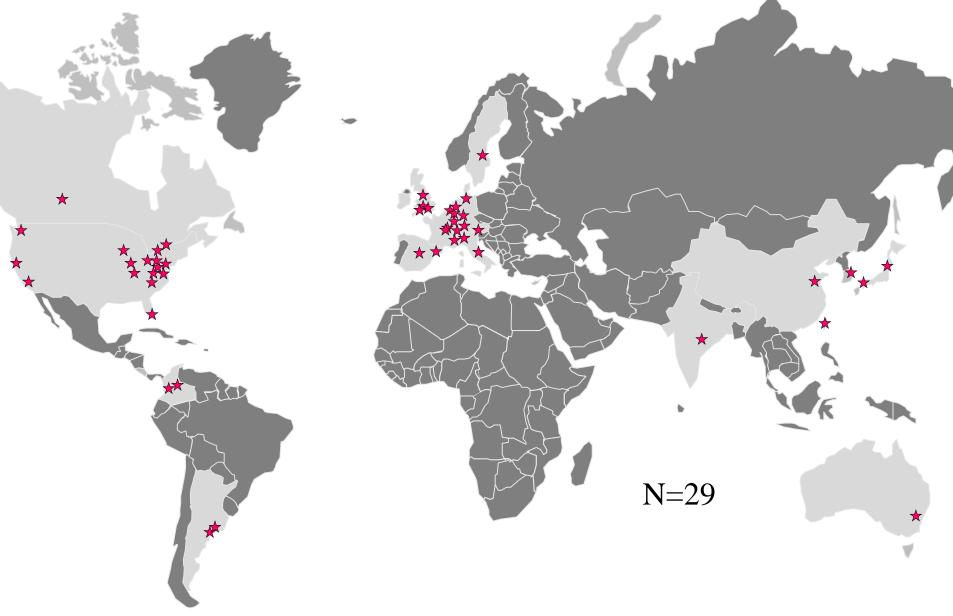

Global Clinical Experience with ITx

(All recipients transplanted between Jan 1985-Jan 2016)

	Total	Pediatric	
Number of Transplants	3194	1731	
Center count	85	64	
Active Centers	29	22	
ITx alone	1429 (44.7%)	622 (35.9%)	
Intestine+Liver	949 (29.7%)	767 (44.3%)	
MVT+Modified MVT	656+160 (25.5%)	299+43 (19.8%)	
Current survivors	1651	883	

Multiple Variable Regression Analysis: Preliminary Results

2001 - 2014 Cases	Overall*		1 Yr Conditional	
Predictor	<u>HR*</u>	P value	HR*	<u>p-v</u>
Infant (0-2 Years)	0.84	0.005	0.71	0.001
Pediatric (3-6 Years)	0.75	0.037	0.79	0.049
Regraft vs. Primary	1.85	0.08	1.26	0.06
Called in from home for IT	0.55	0.01	0.87	0.23
+ Liver component	0.78	0.031	0.68	0.005
Rapamycin Maintenance	0.87	0.023	0.77	0.05

* Lower ratio = improved survival

Causes of Death

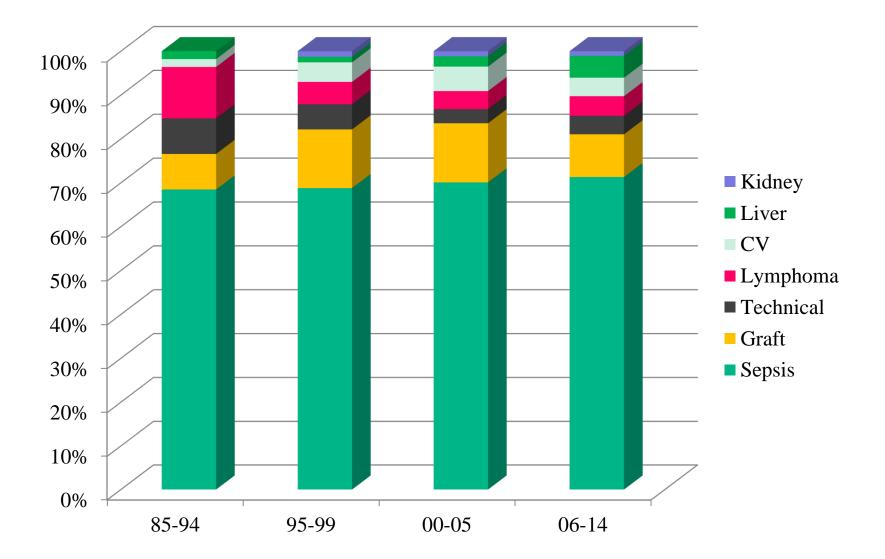

Survival by era: Before and after 2000

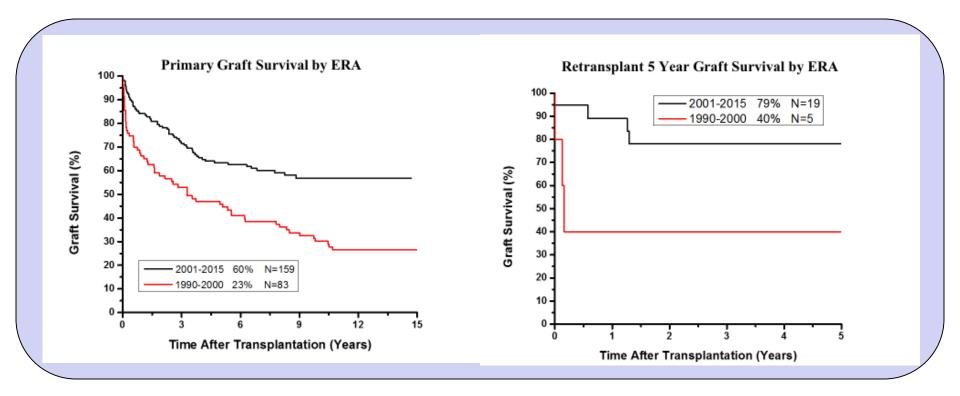

Colon Inclusion Over Time

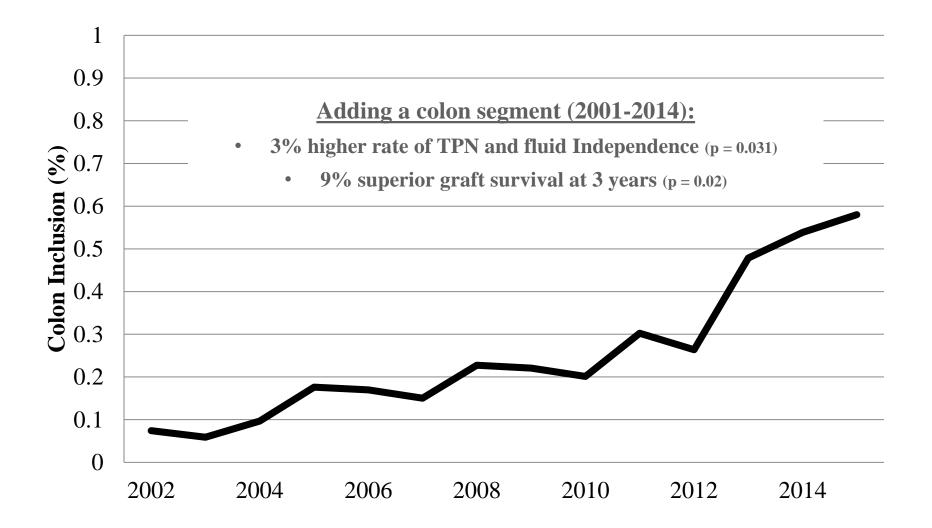

What is New

- Inclusion of colon
- FDA-approved test to predict cellular rejection
- GVHD: failure to repopulate donor allograft mucosa
- Gut microbiome and metabolome as biomarkers

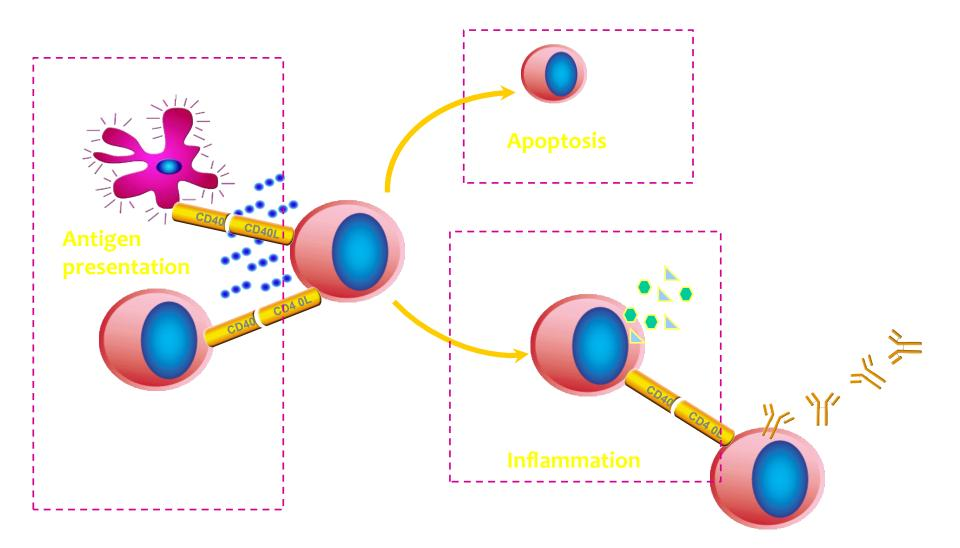

Allospecific CD154+T-cytotoxic memory cells (CD154+TcM)

FDA-approved, August 2014

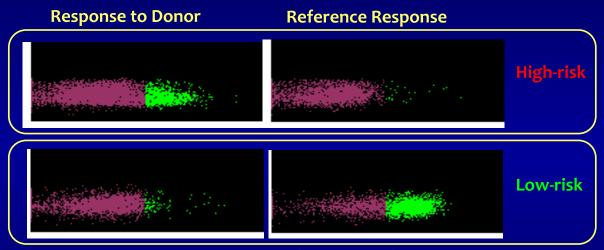

Inflammatory response (CD154+cells)

Organ	Ν	Sensitivity	Specificity	Reference
Liver	58	92%	85%	Am J Transplant, 2009
Intestine	32	93%	88%	Surgery, 2009
Kidney	43	88%	88%	Transplantation, 2011

- Overnite
- Disease-specific
- Personalized
- Rejection-risk index ≥ 1.1

Replacement of donor lymphoid tissue in small-bowel transplants

Prof Yuichi Iwaki, MD, PhD, Prof Thomas E. Starzl, MD, PhD, Atsuhito Yagihashi, MD, PhD, Satoshi Taniwaki, MD, Kareem Abu-Elmagd, MD, Andreas Tzakis, MD, John Fung, MD, PhD, and Satoru Todo, MD, PhD

Departments of Surgery (Prof Y. Iwaki, MD, PhD, Prof T. E. Starzl, MD, PhD, A. Yagihashi, MD, PhD, S. Taniwaki, MD, K. Abu-Elmagd, MD, A. Tzakis, MD, J. Fung, MD, PhD, S. Todo, MD, PhD) and Pathology (Y. Iwaki), University of Pittsburgh School of Medicine, Pittsburgh, Pennsylvania, USA

Lancet. 1991 April 6; 337(8745): 818-819.

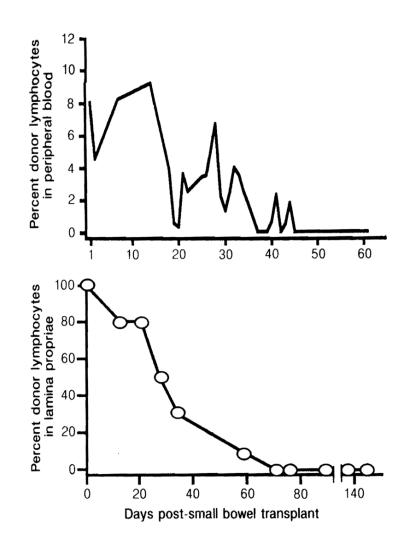

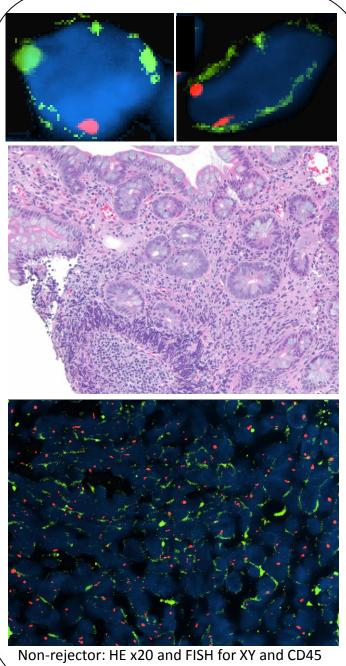

with 100% female (XX) population of graft

Refractory GVHD: failed repopulation of lamina propria with recipient immune cells

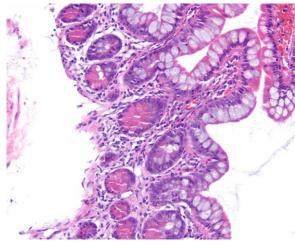

Allograft biopsy no ACR

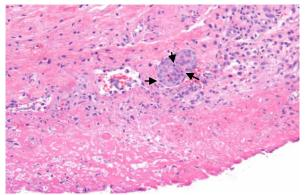

Skin GVHD: Ulcerated skin, loss of keratinocytes (lower edge), adnexal gland with frequent apoptoses (black arrows)

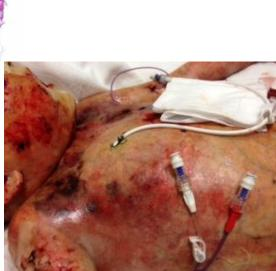

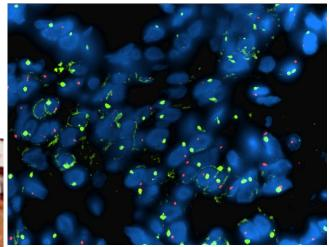

Allograft lamina propria 97% CD45+cells (green outline) are XY+ in girl with GVHD

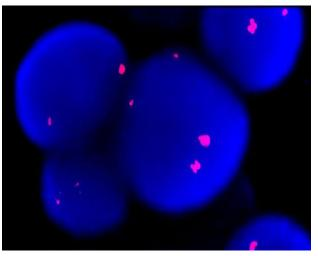

Bone marrow biopsy shows 100% XX cells in girl with GVHD

The gut microbiome and metabolome

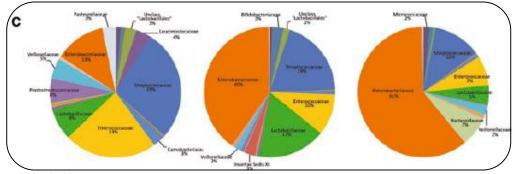

Oh et al. American Journal of Transplantation 2012; 12: 753-762

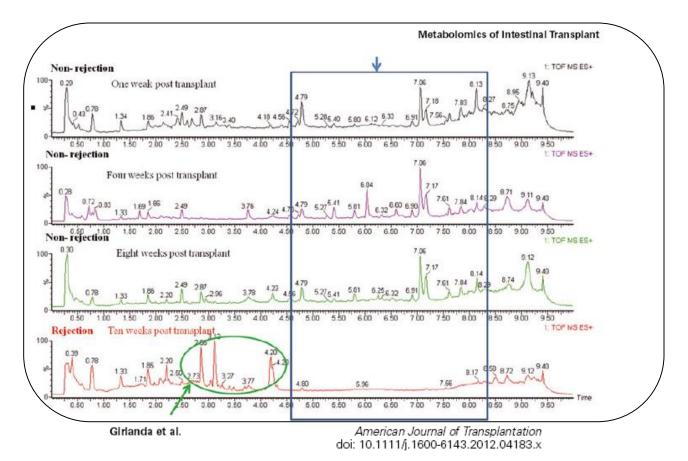

Summary

- Intestine Tx is a viable option for refractory short gut syndrome.
- Survival continues to improve, except isolated ITx with 50% median 5-year graft survival
- Surveillance of rejection and infection has been critical
- Cohesive team which includes intestinal rehab services
- Complex management needs requires multidisciplinary team including interventional radiology, advanced GI imaging, pharmacology, nutritional support
- INSTITUTIONAL SUPPORT





Acknowledgements

George Mazariegos, MD Kyle Soltys, MD Geoff Bond, MD Adriana Zeevi, PhD Robert Squires, MD Jeffrey Rudolph, MD Feras Alissa, MD Diana Shellmer

- 5RO1Al49156-05, 5RO1Al073895-05.
- Puleo, Herridge and Giventer-Braff families.
- Szalay family foundation.
- Hillman Foundation of Pittsburgh
- Plexision, Pittsburgh, PA.

Summary

Viable option for refractory short gut Survival continues to improve, except isolated ITx which lag its peers with 50% median 5-year graft survival High incidence of rejection and complexity requires multidisciplinary team including interventional radiology, avanced Chimaging

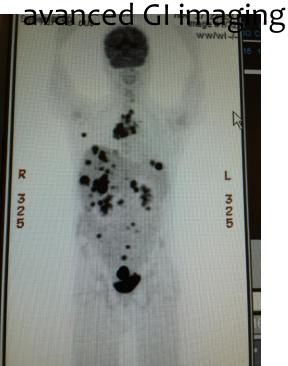

Immunological

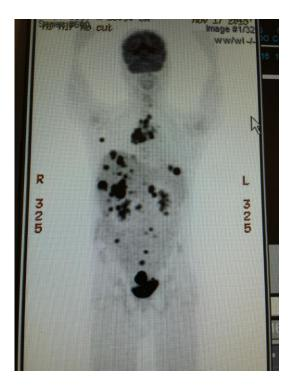

11/103=107%